

Παθήσεις συγγενείς

• Η νόσος

<http://radiographics.rsna.org/content/26/5/1531.full>

• Η νόσος, ε/ε

<http://www.ajronline.org/content/183/5/1497>

• Η νόσος, ε/ε

<http://www.learningradiology.com/archives/86/COW%20230-Mourier-Kuhn/mourierkuhnconnect.html>

• Η νόσος, ε/ε

• Η νόσος, ε/ε

<http://radiology.rsna.org/content/217/2/441.long>

<http://medicine.medscape.com/article/412554-overview#a20>

• Η νόσος, ε/ε (scimitar)

<http://radiographics.rsna.org/content/27/5/1323.full>

<http://www.ajronline.org/content/183/5/1497>

Παθήσεις του τραχειοβρογχικού δένδρου

• Η νόσος, ε/ε

http://radiographics.rsna.org/content/22/suppl_1/S215

• Η νόσος, ε/ε

• Η νόσος, ε/ε

• Η νόσος, ε/ε



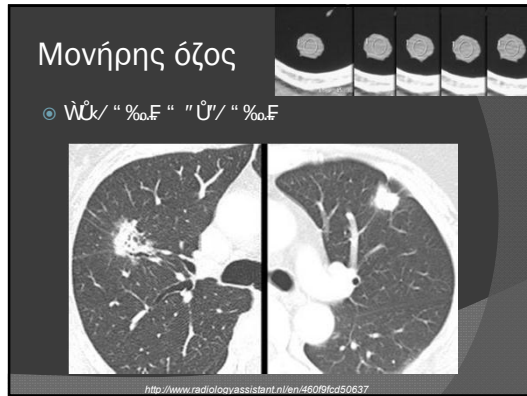

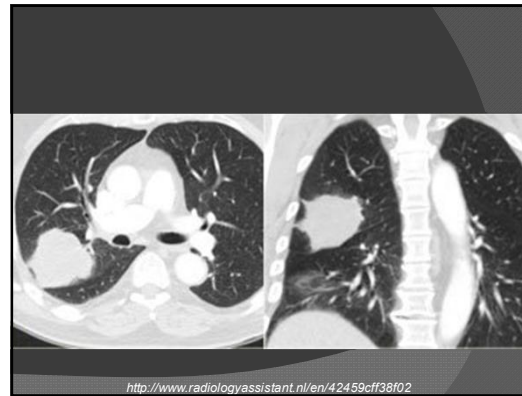

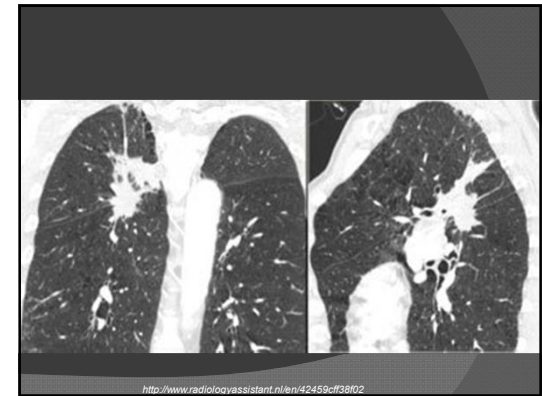

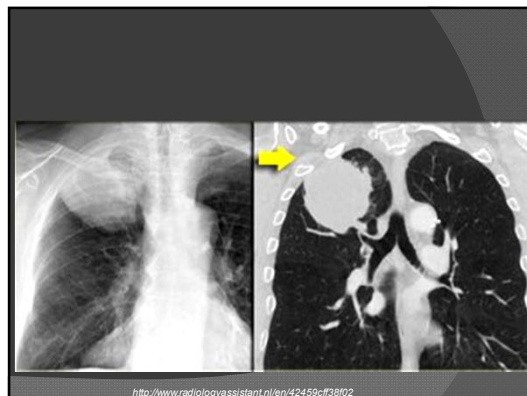

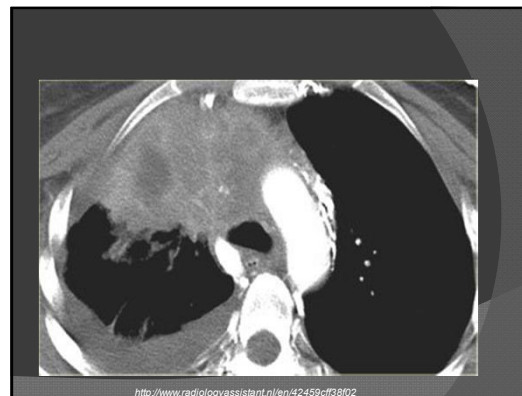

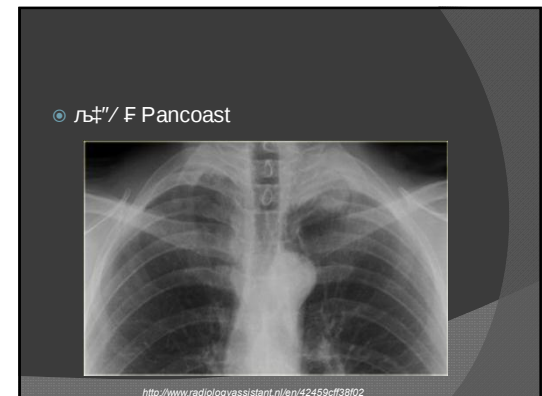

● 肺癌 / Pancoast



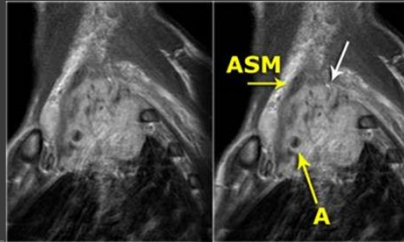

<http://www.radiologyassistant.nl/en/42459c#f38f02>



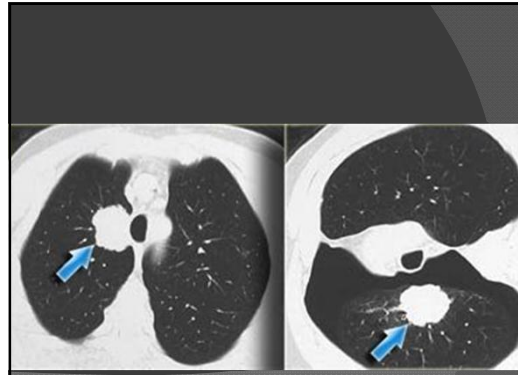

<http://www.radiologyassistant.nl/en/42459c#f38f02>

Σταδιοποίηση – TNM – T

	Diam	Scopy	Atelectasis	Invasion	Nodules
T1	T1a < 2cm T1b: 2-3cm	No invasion lobar bronchus			
T2	T2a: 3-5cm T2b: 5-7cm	> 2cm to carina	Lobar atelectasis or obstructive pneumonia to hilus		
T3	> 7cm	< 2cm to carina	Whole lung	Chest wall diaphragm mediast pleura pericard	Nodules in same lobe
T4		Tumor in carina		Heart great vessels trachea esophagus spine	Nodules in other ipsilateral lobes

<http://www.radiologyassistant.nl/en/42459c#f38f02>

Σταδιοποίηση – TNM – N



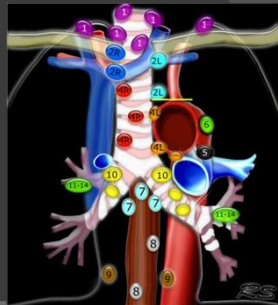

<http://www.radiologyassistant.nl/en/42459c#f38f02>



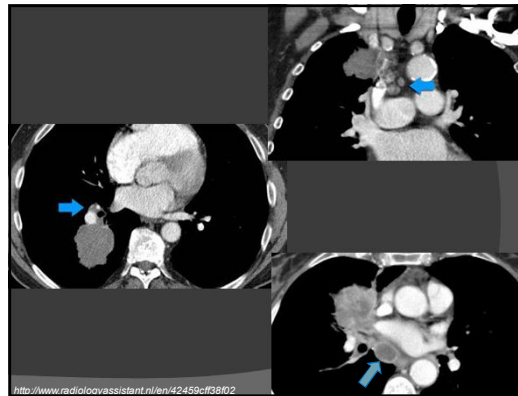

<http://www.radiologyassistant.nl/en/42459c#f38f02>



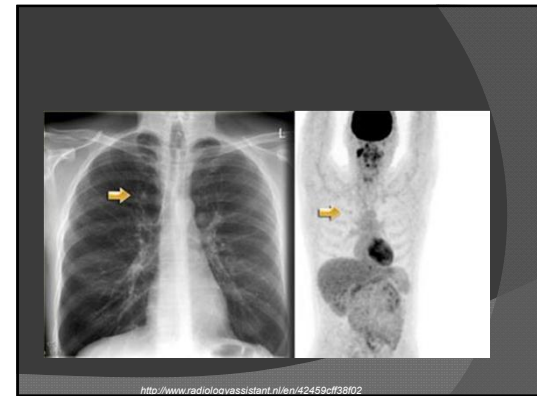

<http://www.radiologyassistant.nl/en/42459c#f38f02>



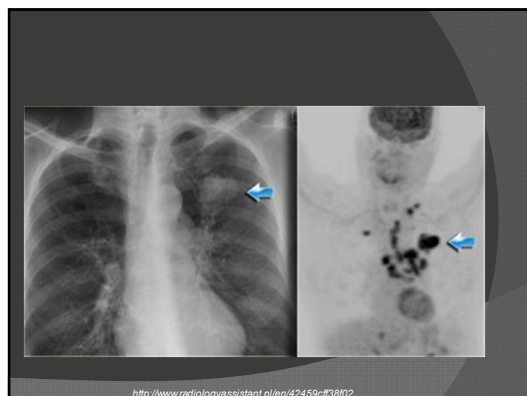

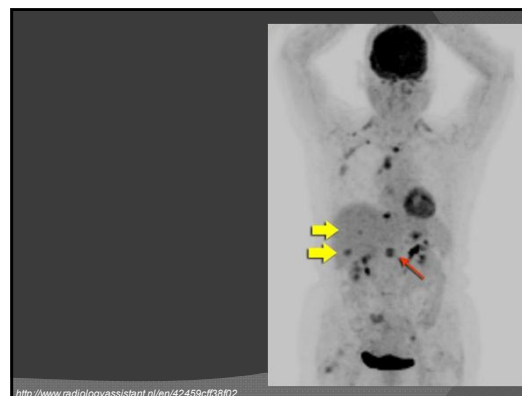

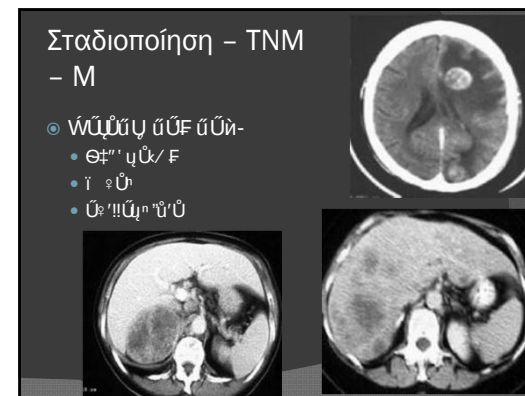

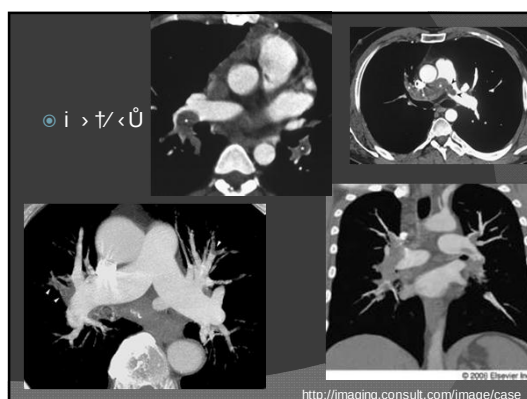

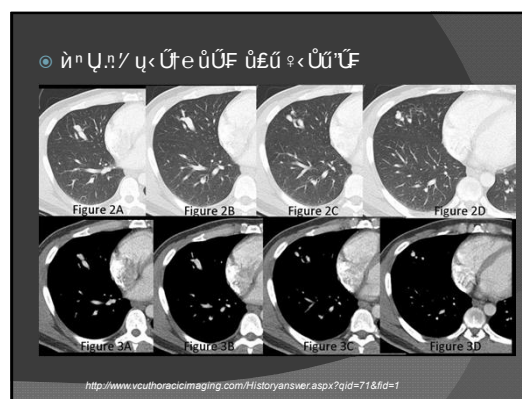

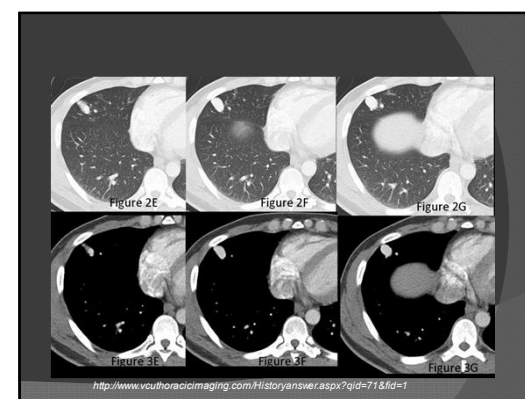

Διάχυτες πνευμονικές νόσοι

Ψευδο-εστιακές αλλοιώσεις

- Ψευδο-εστιακές αλλοιώσεις
- Ψευδο-εστιακές αλλοιώσεις
- Ψευδο-εστιακές αλλοιώσεις
- Ψευδο-εστιακές αλλοιώσεις
- Ψευδο-εστιακές αλλοιώσεις
- Ψευδο-εστιακές αλλοιώσεις

• Ψευδο-εστιακές αλλοιώσεις



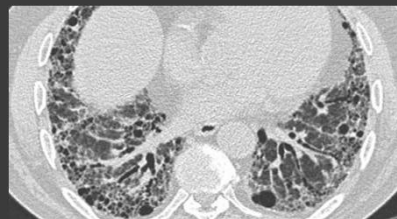

<http://www.radiologyassistant.nl/en/42d94cd0c326b>

• Ψευδο-εστιακές αλλοιώσεις



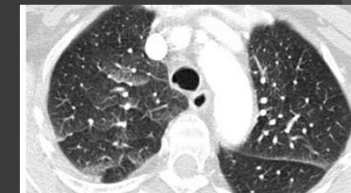

<http://www.radiologyassistant.nl/en/42d94cd0c326b>

• Ψευδο-εστιακές αλλοιώσεις



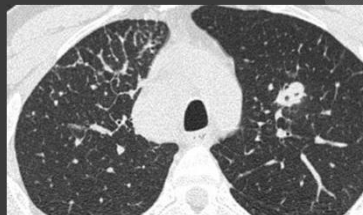

<http://www.radiologyassistant.nl/en/42d94cd0c326b>

Διάχυτες πνευμονικές νόσοι

Ψευδο-εστιακές αλλοιώσεις

- Ψευδο-εστιακές αλλοιώσεις
- Ψευδο-εστιακές αλλοιώσεις
- Ψευδο-εστιακές αλλοιώσεις
- Ψευδο-εστιακές αλλοιώσεις
- Ψευδο-εστιακές αλλοιώσεις
- Ψευδο-εστιακές αλλοιώσεις

• Ψευδο-εστιακές αλλοιώσεις





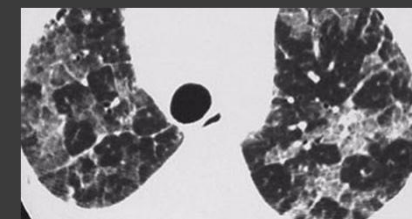

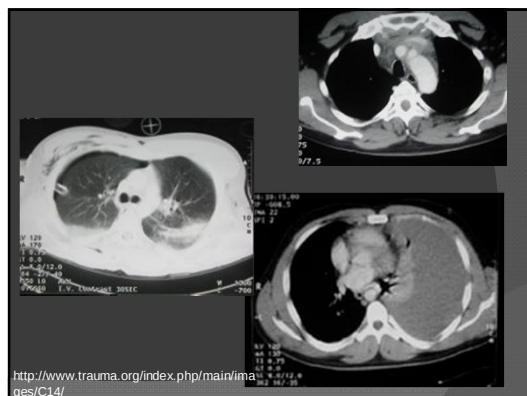

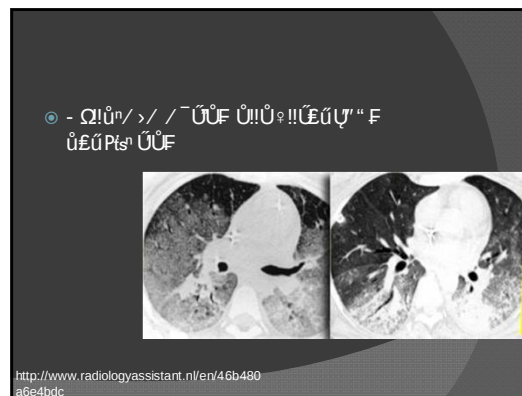

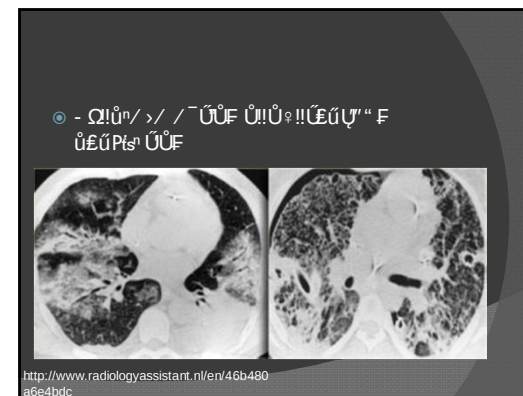

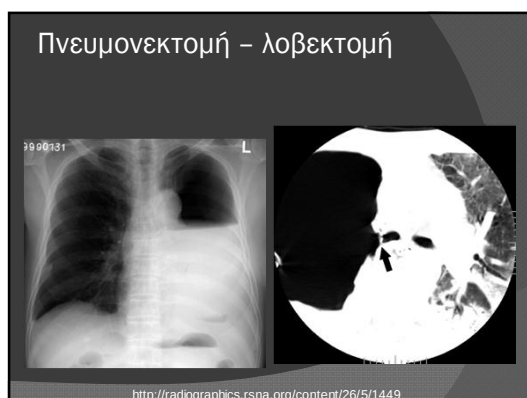

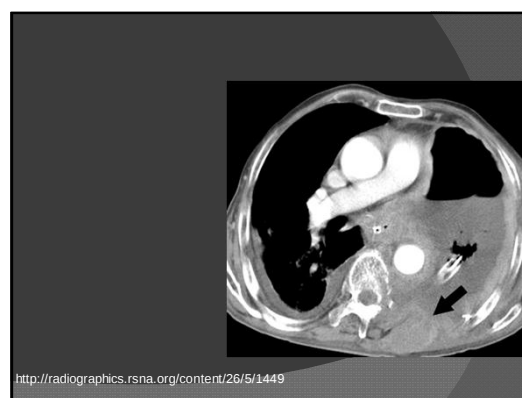

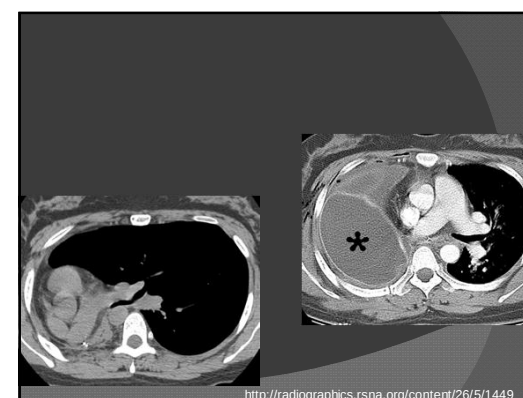

Επεξεργασία εικόνων

- - 100% 100% 100% 100%
- 100% 100% 100% 100%
- - 100% 100% 100% 100%
- 100% 100% 100% 100%

Πρόσθιο μεσοθωράκιο - Θύμος αδέννας

- 100% 100% 100% 100%
- 100% 100% 100% 100%
- 100% 100% 100% 100%
- 100% 100% 100% 100%

- 100% 100% 100% 100%
- 100% 100% 100% 100%
- 100% 100% 100% 100%
- 100% 100% 100% 100%



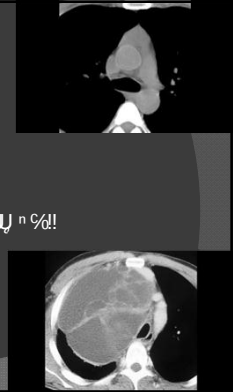

www.radiologyassistant.nl/en/4620a193b679d

Πρόσθιο μεσοθωράκιο - Θυρεοειδής αδέννας

- 100% 100% 100% 100%
- 100% 100% 100% 100%
- 100% 100% 100% 100%
- 100% 100% 100% 100%



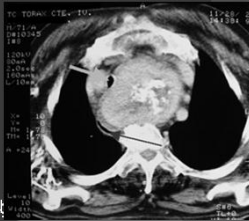

http://radiographics.rsna.org/content/22/suppl_1/S215

Πρόσθιο μεσοθωράκιο - Παραθυρεοειδείς αδέννες

- 100% 100% 100% 100%
- 100% 100% 100% 100%
- 100% 100% 100% 100%
- 100% 100% 100% 100%



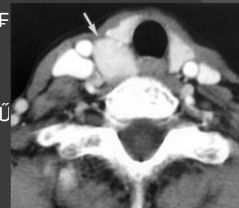

http://www.ajronline.org/content/170/2/495/F8

Πρόσθιο μεσοθωράκιο - Λέμφωμα

- 100% 100% 100% 100%
- 100% 100% 100% 100%
- 100% 100% 100% 100%
- 100% 100% 100% 100%

