ΑΞΟΝΙΚΗ ΤΟΜΟΓΡΑΦΙΑ ΚΑΡΔΙΑΣ

- —€..< "P680""
 û'û'n'Û'" û!!TÛ.û
- —€..< "Ps/!!""
 û'û'n'Û'" û!!TÛ.û
- ðʔ"/ > û
 û'û'TÛ!û...



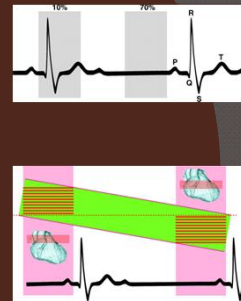

Τεχνική

- - ɛɪpɛ ʔ!!'ú > ʔí' Vú
- ɪ!!ʔʊn/ > 'ʔ ɛn/ ʔ ʊ' ɛ
- ʔɛ% ɛ' ʔ' ʔ' ʔ, ɛ
- ʔn ɛ% ʔ
- ʔ n ʔ / ʔ' ʔ, < ʔ !!
- ʔ ʔ' > ʔ' ʔɛ ʔ' ʔ
ɛn/ ʔ' > ʔ' ʔ



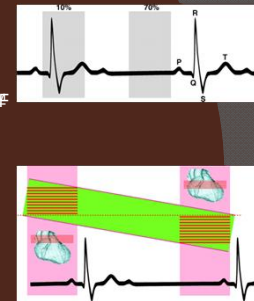

Τεχνική

- Calcium scoring
w + t % T F
U u + U U w . F U u !
U : U u u U P S U : U u > U
U U U u P S U / U
U . x U ! U e !!
U U l e U U u !
• u E U ' / (U U U U .) U ' U ..
U E U E / Q



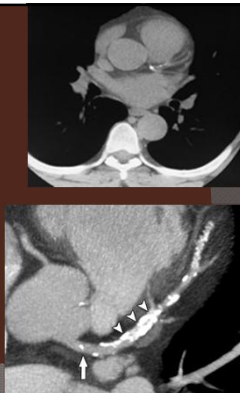

- wǔ₅ pǔ fǔ > ' fǎ 'ǔ/ fǔ/ ǔ''' " ǔ₅ǔ''' TM'ú...
- W''' n TMpitch (0,2-0,5)



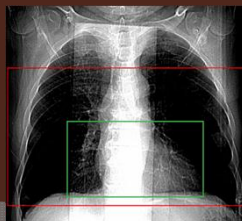

Συγχρονισμός έγχυσης



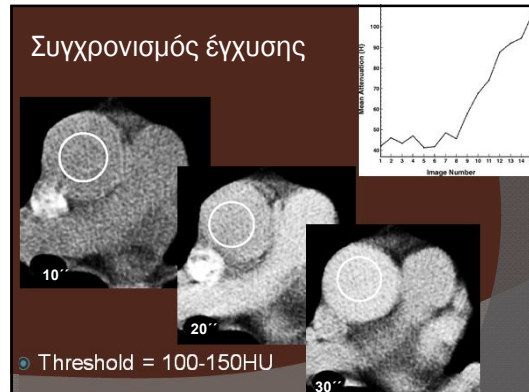

- 100-150ml 370-400mg/ml
- 4-5ml/sec



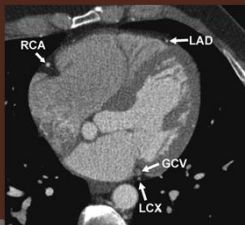

- μΤ, αγγειογραφία



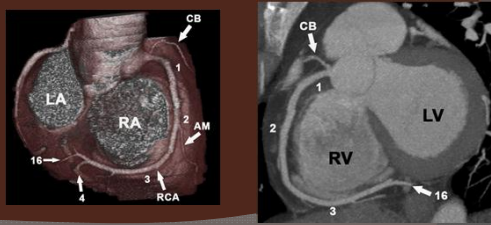

- αγγειογραφία



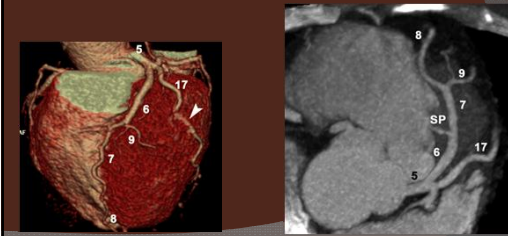

Άξονες της καρδιάς

- short-axis view



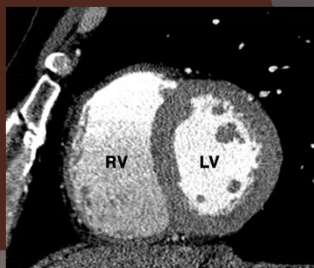

Άξονες της καρδιάς

- long-axis two-chamber view



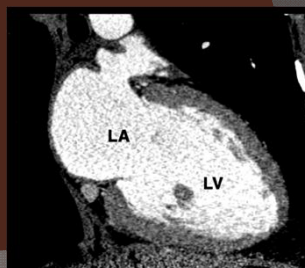

Άξονες της καρδιάς

- long-axis three-chamber view

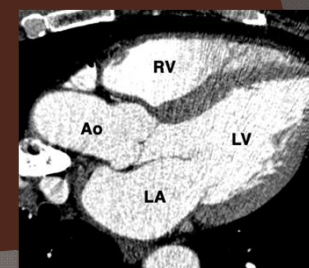

Άξονες της καρδιάς

- long-axis four-chamber view

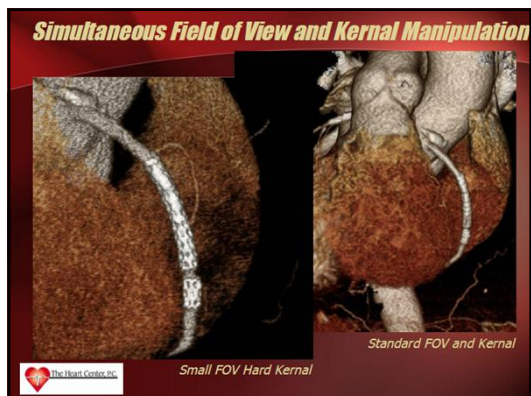

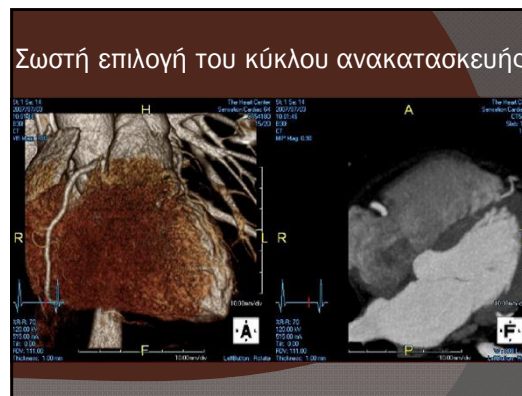

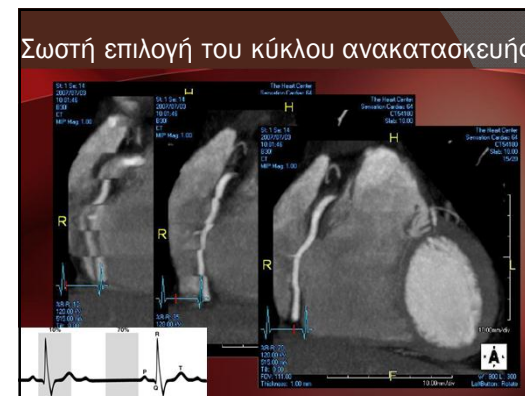

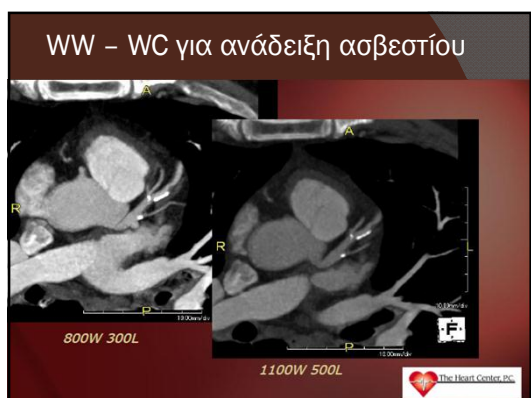

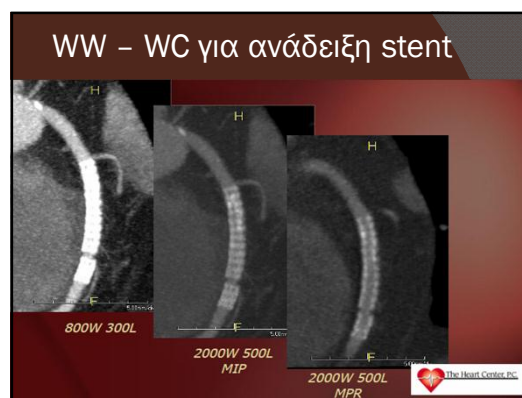

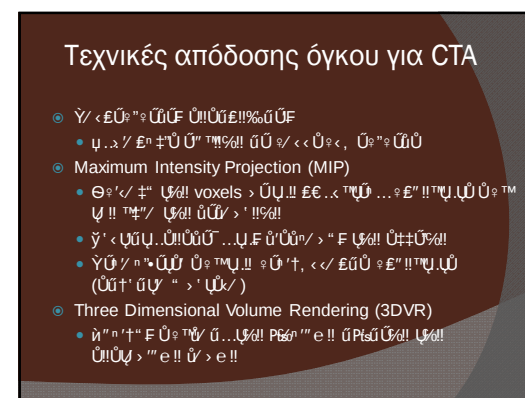

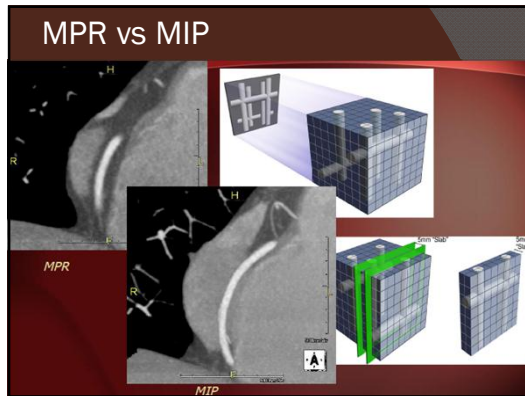

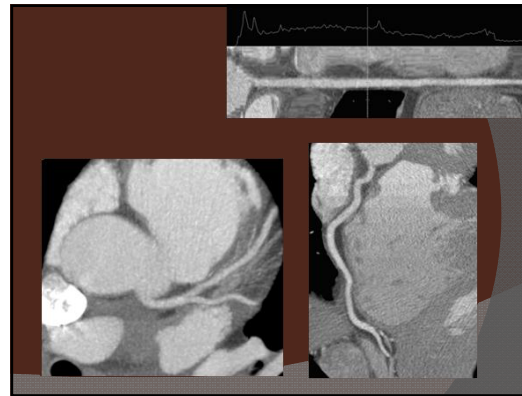

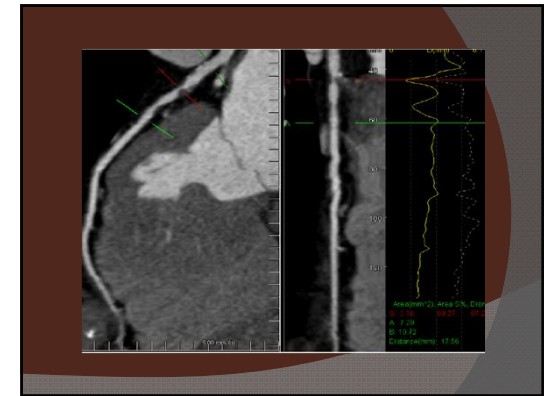

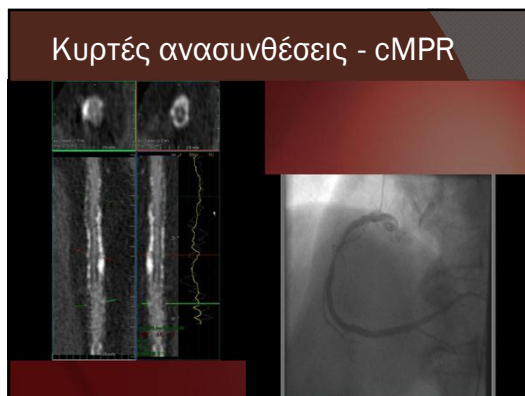

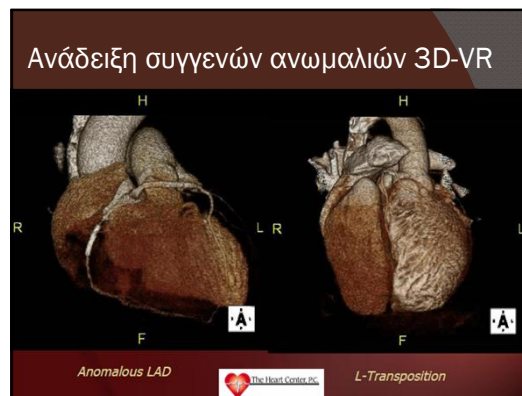

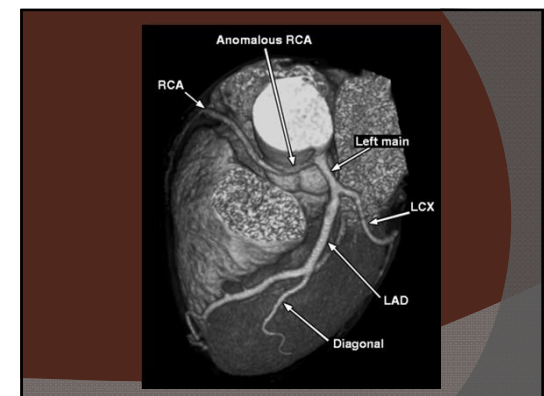

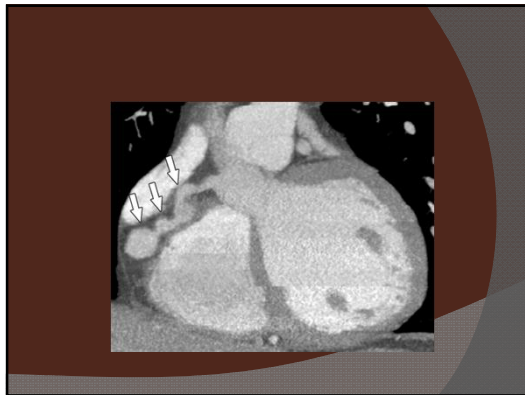

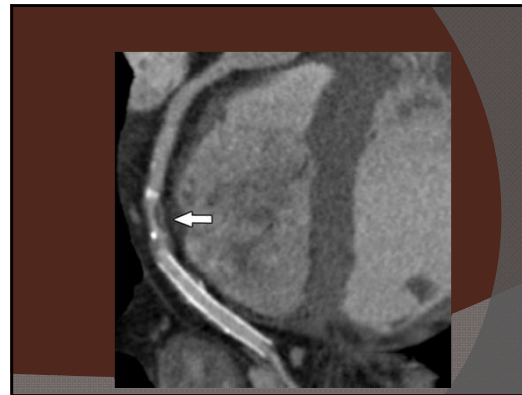

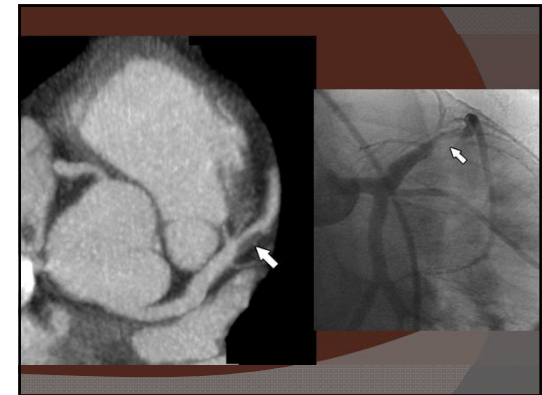

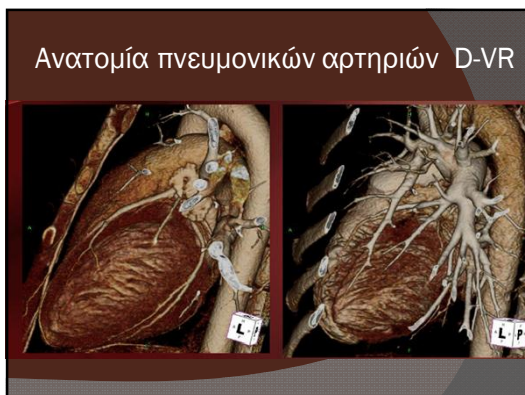

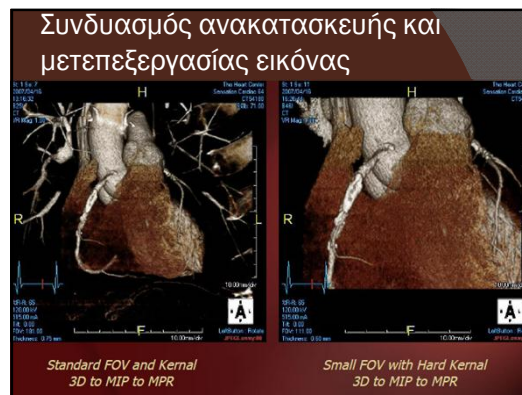

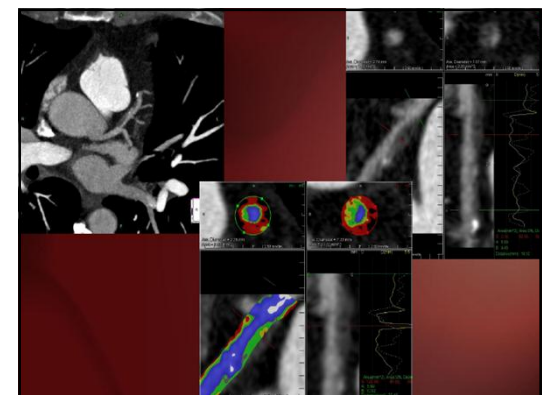

Μελέτη καρδιακής λειτουργίας

• $\frac{1}{2} \frac{dV}{dt}$, $\frac{1}{2} \frac{dV}{dt}$ / Ω $\frac{1}{2} \frac{dV}{dt}$



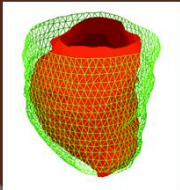

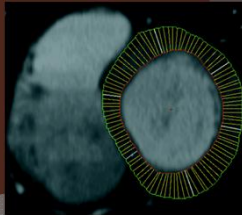

Μελέτη λειτουργίας της αριστεράς κοιλίας

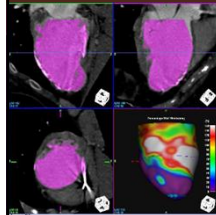

Figure 52

Endocardial End Diastolic Volume: 260.17 ml
 Endocardial End Systolic Volume: 213.01 ml
 Effective Volume: 47.16 ml
 Stroke Volume: 47.16 ml
 End Diastolic Myocardial Volume: 851.05 cm³

Volume	1	2	3	4	5	6
Volume (ml)	248.39	216.93	191.82	193.13	209.22	218.93
% of	9.4%	11.8%	18.0%	18.9%	23.8%	56.4%

Volume	7	8	9	10	11
Volume (ml)	244.53	243.56	255.56	246.17	241.67
% of	68.8%	73.0%	86.5%	74.8%	70.8%

